



Access this article online

Quick Response Code:



Website:

www.turkjemergmed.com

DOI:

10.4103/2452-2473.348439

A successfully treated Brugada syndrome presenting in ventricular fibrillation preceded by fever and concomitant hypercalcemia

Hiroki Nakamura^{1*}, Yoshikazu Sato², Ryoko Ishii³, Yuichi Araki¹

Departments of ¹Emergency Medicine, ²Cardiovascular Medicine and ³Endocrinology and Metabolism, Tsuchiura Kyodo Hospital, Tsuchiura, Ibaraki, Japan

*Corresponding author

Abstract:

Brugada syndrome (BS) is a genetic channelopathy syndrome that causes fatal cardiac dysrhythmias and sudden death. Fever and antiarrhythmics are aggravating factors of BS. There are many reports about BS preceded by fever but fewer reports on BS caused by hypercalcemia (HC). Here, we describe a unique case of BS preceded by concurrent fever and HC. A 46-year-old male visited the emergency department for malaise and fever. During admission, he suddenly developed cardiac arrest and ventricular fibrillation (VF). After resuscitation, electrocardiogram (ECG) showed “coved-type” ST elevation in V1 and V2, which led to the diagnosis of BS. This ST change declined after the fever subsided. He also had HC at the same time. After admission, he developed septic shock. We started treatment assuming that it was caused by the aggravation of ulcerative colitis, and liver abscess was revealed on contrast-enhanced computed tomography. After the infection was controlled, we implanted an implantable cardioverter defibrillator (ICD) and he was discharged. The cause of HC appeared to be an ectopic parathyroid adenoma, and calcium was normalized after tumor resection. In addition, this patient had nonfunctional pituitary adenoma and a nonfunctional adrenal tumor. His condition was indicative of multiple endocrine neoplasia type 1. This patient had BS presenting as VF induced by fever due to liver abscess and early repolarization, increasing the risk of arrhythmic events to carry out ICD implantation. HC can contribute to induce arrhythmia.

Keywords:

Brugada syndrome, case report, early repolarization, hypercalcemia, multiple endocrine neoplasia type 1, sudden cardiac death, ventricular fibrillation

Introduction

Brugada syndrome (BS) is a genetic channelopathy syndrome that causes fatal cardiac dysrhythmias and sudden death. Fever, antiarrhythmics, and electrolytes are the unmasking and aggravating factors of BS.^[1] There are many reports stating BS that is precipitated by fever.^[2] However, few studies have reported

that preceding hypercalcemia (HC) and subsequent arrhythmia are related to BS.^[3-6] Here, we describe a unique case of BS preceded by fever and HC.

Case Presentation

A 46-year-old man weighing 63 kg with ulcerative colitis had malaise, fever, and loss of appetite 3 days before admission. On arrival at the emergency department, his blood pressure was 124/46 mmHg, heart rate was 122 beats per min, SpO₂ was

This is an open access journal, and articles are distributed under the terms of the Creative Commons Attribution-NonCommercial-ShareAlike 4.0 License, which allows others to remix, tweak, and build upon the work non-commercially, as long as appropriate credit is given and the new creations are licensed under the identical terms.

How to cite this article: Nakamura H, Sato Y, Ishii R, Araki Y. A successfully treated Brugada syndrome presenting in ventricular fibrillation preceded by fever and concomitant hypercalcemia. *Turk J Emerg Med* 2022;22:163-5.

For reprints contact: WKHLRPMedknow_reprints@wolterskluwer.com

Submitted: 03-12-2021

Revised 1: 30-12-2021

Revised 2: 20-01-2022

Accepted: 21-01-2022

Published: 01-07-2022

ORCID:

HK: 0000-0002-1039-7246

YS: 0000-0002-3939-4954

RI: 0000-0001-5917-4855

YA: 0000-0001-8641-7664

Address of the correspondence:

Dr. Hiroki Nakamura,
Department of Emergency
Medicine, Tsuchiura
Kyodo Hospital, 4-1-1
Otsuno, Tsuchiura,
Ibaraki 300-0028, Japan.
E-mail: hinakamura-kob@umin.ac.jp

98% in room air, respiratory rate was 16/min, body temperature was 40.2°C, and he was alert. He was lying in bed because of chills and nausea. Suddenly, the patient developed cardiac arrest, and chest compression and tracheal intubation were immediately initiated. Electrocardiogram (ECG) showed ventricular fibrillation (VF). Defibrillation was performed twice, and adrenaline was administered once. After resuscitating the patient, a cardiologist diagnosed the patient with BS because the ECG showed a “coved-type” ST elevation in V1 and V2 [Figure 1, No. 4]. This was improved when the patient’s fever subsided with acetaminophen [Figure 1, No. 3]. He also had HC level of 14.8 mg/dL at the same time. After admission to the intensive care unit, he developed hypotension. We suspected septic shock from ulcerative colitis exacerbation because computed tomography (CT) scan showed a high-density area in the descending colon and blood sample data, which showed an increase in the lactate level, white blood cell count, and procalcitonin level. We initiated tazobactam-piperacillin and vasopressors. On day 2 of admission, extubation was

performed because the patient was stable. On day 5 of admission, fever reoccurred, and a contrast-enhanced CT scan revealed a round low-density area of his liver in both the arterial and venous phases, which was determined to be a liver abscess. We changed the antibiotics to meropenem and vancomycin and maintained the same for 3 weeks and performed puncture drainage. After the infection was controlled, on day 30 of admission, the cardiologist confirmed a positive pilsicainide test result, and implantation of an implantable cardioverter defibrillator (ICD) was performed. The patient was then discharged. The patient’s family history revealed that one of his maternal uncles had experienced sudden death. An endocrinologist examined the causes of HC. It was associated with high parathyroid hormone levels, and on investigation with Tc scintigraphy, abnormal uptake in the anterior mediastinum was observed. After his discharge, tumor resection was performed. Further, ECG and serum calcium level were followed up and treated [ECG is shown in Figure 1, No. 1 and 2]. Pathological diagnosis was determined for an ectopic parathyroid adenoma. In addition, CT and magnetic resonance imaging revealed tumors in the pituitary and adrenal glands. The endocrinologist proved that these were nonfunctional pituitary adenomas and nonfunctional adrenal tumors. The patient was finally presumed to have multiple endocrine neoplasia type 1 (MEN1). Written informed consent was obtained from the patient for the publication of this case report and accompanying images.

Discussion

BS is a rare, fatal genetic arrhythmia without organic disease and is classified into type 1 and 2 according to its characteristic ECG waveform.^[1] Patients with prior sudden cardiac arrest (SCA) or a history of syncope are more likely to experience a future arrhythmic event than asymptomatic patients.^[7] Fever has been described as a trigger for the Brugada waveform or SCA.^[8] Among patients with asymptomatic type 1 BS, the risk of fatal arrhythmic events is 0.5%–0.8%/year in spontaneous pattern, 0%–0.35%/year in drug-induced pattern, and 0.9%/year in fever-induced pattern.^[2] Early repolarization is a common ECG finding and characterized by J point elevation ≥ 0.1 mV in ≥ 2 continuous inferior and lateral leads displaying either a slurred or notched morphology. Studies have reported that early repolarization increases the risk for SCD.^[9] BS with early repolarization has a greater risk for arrhythmic events than BS without early repolarization.^[10] In addition, inferolateral early repolarization location confers a higher risk of arrhythmia.

Based on his history of present illness and ECG, we diagnosed the patient with BS and assumed that

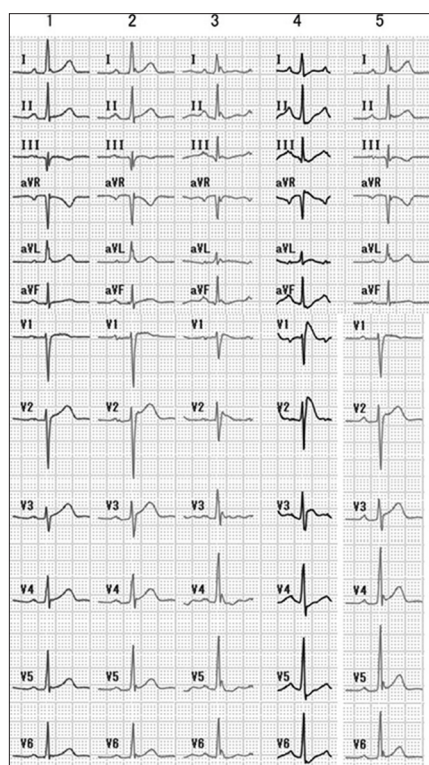

Figure 1: A series of electrocardiogram change. (1) Electrocardiogram was taken on October 4, 2021. Serum calcium was 9.7 mg/dL. J point elevation is decreased compared to the electrocardiogram of No. 5. (2) Electrocardiogram was taken on June 28, 2021. Serum calcium was 13.8 mg/dL. (3) Electrocardiogram was taken at 18:05 on March 24, 2021. After administering, acetaminophen showed reduction of coved pattern. Body temperature was 38.9°C. (4) Electrocardiogram was taken at 16:45 on March 24, 2021. After the return of spontaneous circulation, electrocardiogram showed coved-type ST elevation in V1 and V2. This is the type 1 Brugada electrocardiogram pattern. Serum calcium was 14.8 mg/dL, and body temperature was 40.2°C. (5) Electrocardiogram was taken on September 25, 2017, showed J point elevation in I, aVL, V2, V4–V6. This is early repolarization pattern. There were no data on the serum calcium level

this was induced by fever. Moreover, there was inferolateral early repolarization [Figure 1, No. 2-5]. These findings suggest that the patient was at high risk for arrhythmic events. Therefore, an ICD was implanted.

Sonoda *et al.* reported that HC was more likely to cause J point elevation.^[5] In this case, J point elevation in No. 1 ECG of normal serum calcium level is decreased compared to No. 2 ECG, which serum calcium level is still high. Although it is difficult to evaluate the extent of HC contribution to the J point elevation, this reduction of J point elevation after serum calcium level had been normalized could indicate that HC caused J point elevation and could be a part of trigger to the induction of arrhythmia. There are some case reports of Brugada-like ECG pattern and VF associated with HC due to hyperparathyroidism,^[3,4,6] in which ICD was not implanted because hyperparathyroidism was thought to be the main cause. In our case, the patient had both fever and HC before cardiac arrest. The coved-type ST elevation was immediately resolved when the patient's fever improved. It indicates that HC was irrelevant, and fever was probably the only cause of arrhythmia. However, HC is also known to contribute to the induction of arrhythmia. Moreover, as the HC improved, the J point elevation also decreased. From this fact, we cannot deny the involvement of HC in the development of arrhythmia. The cause of HC was determined to be an ectopic parathyroid adenoma, and this patient had a nonfunctional pituitary adenoma with a nonfunctional adrenal tumor. Therefore, he was considered to have MEN1.

Conclusions

BS can present in fatal arrhythmic events as in our case, which can be precipitated by fever. Even though the Brugada pattern improved after the fever had resolved, the J point elevation still persisted until calcium level improved, which indicates HC can be a potential trigger to the induction of VF.

Acknowledgments

I would like to thank the staff at Tsuchiura Kyodo Hospital and Editage (www.editage.com) for English language editing.

Financial support and sponsorship

None.

Conflicts of interest

None declared.

Author contributions

HN, YA, and YS were involved in the initial management of this case. YS diagnosed the patient's disease and performed ICD. RI searched for the cause of his hypercalcemia and suggested the diagnosis of MEN1. HN wrote the paper. All authors read and approved the final manuscript.

Data availability statement

None.

Ethical statement

None.

Consent

Written informed consent was obtained from the patient for the publication of this case report and accompanying images.

Declaration of patient consent

The authors certify that they have obtained all appropriate patient consent forms. In the form, the patient has given their consent for his images and other clinical information to be reported in the journal. The patient understand that his names and initials will not be published and due efforts will be made to conceal their identity, but anonymity cannot be guaranteed.

References

1. Brugada J, Campuzano O, Arbelo E, Sarquella-Brugada G, Brugada R. Present status of Brugada syndrome: JACC state-of-the-art review. *J Am Coll Cardiol* 2018;72:1046-59.
2. Mizusawa Y, Morita H, Adler A, Havakuk O, Thollet A, Maury P, *et al.* Prognostic significance of fever-induced Brugada syndrome. *Heart Rhythm* 2016;13:1515-20.
3. Wu LS, Wu CT, Hsu LA, Luqman N, Kuo CT. Brugada-like electrocardiographic pattern and ventricular fibrillation in a patient with primary hyperparathyroidism. *Europace* 2007;9:172-4.
4. Zeb M, McKenzie DB, Naheed B, Gazis T, Morgan JM, Staniforth AD. Hypercalcaemia and a Brugada-like ECG: An independent risk factor for fatal arrhythmias. *Resuscitation* 2010;81:1048-50.
5. Sonoda K, Watanabe H, Hisamatsu T, Ashihara T, Ohno S, Hayashi H, *et al.* High frequency of early repolarization and Brugada-type electrocardiograms in hypercalcemia. *Ann Noninvasive Electrocardiol* 2016;21:30-40.
6. Shiozaki M, Sumiyoshi M, Tabuchi H, Hayashi H, Tamura H, Inoue K, *et al.* A case of J Wave syndrome due to severe hypercalcemia with ventricular fibrillation storm and successful treatment of isoproterenol infusion. *Int Heart J* 2021;62:924-6.
7. Probst V, Veltmann C, Eckardt L, Merzagalli PG, Gaita F, Tan HL, *et al.* Long-term prognosis of patients diagnosed with Brugada syndrome: Results from the FINGER Brugada Syndrome Registry. *Circulation* 2010;121:635-43.
8. Adler A, Topaz G, Heller K, Zeltser D, Ohayon T, Rozovski U, *et al.* Fever-induced Brugada pattern: How common is it and what does it mean? *Heart Rhythm* 2013;10:1375-82.
9. Haïssaguerre M, Derval N, Sacher F, Jesel L, Deisenhofer I, de Roy L, *et al.* Sudden cardiac arrest associated with early repolarization. *N Engl J Med* 2008;358:2016-23.
10. Georgopoulos S, Letsas KP, Liu T, Kalafateli M, Korantzopoulos P, Bürkle G, *et al.* A meta-analysis on the prognostic significance of inferolateral early repolarization pattern in Brugada syndrome. *Europace* 2018;20:134-9.